1.Whic	1. Which one appears on tooth first?		
a.	materia alba		
b.	<u>Pellicle</u>		
c.	bacterial biofilm		
	itelukast for asthma. MOA? Leukotrine receptor antagonist (LTRAs) are preventer tablets, not ls, for children under 5, by blocking leukotriens stop the inflammation and swelling.		
3. whic	ch one in wax try in for complete denture?		
a.	Facebow record		
b.	Esthetic		
4. Dee	pest part of occlusal rest for RPD		
a.	Central fossa		
b.	marginal ridge is the ans		
c.	Lingual wall		
d.	Facial wall		
5. wha	t is Hazard communication?		
a)	to protect office staffs from panoramic X-ray		
b)	to protect patients and staffs from chemical material is the ans		
c)	some other options		
6. whic	ch one related to hazard communication?		
a.	EPA		
b.	OSHO ans		
6. FDA is conducting a clinical trial about a new drug on animals and human. What is the phase 3 of this study?			
a.	to see if the drug is cancerous on animal or not		
b.	to find the effective dose of the drug group said b		

c.	to find the MOA of drug
d.	> there was another option which I think it was the correct answer but I don't remember it
7. whic	th one not effective in early childhood caries
a)	Bottle of water+ fluoride
b)	Bottle of water is the ans
c)	Juice
d)	Mother breast milk
8. 9 yea	ars old baby, fever for 3 days, vesicle in oral mucosa, lymphadenopathy?
a)	Cat scratch fever
b)	Infectious mononucleosis
c)	Aphthous
9. mac	roglossia not seen
a.	Amyloidosis
b.	Hyperparathyroidism(group answered)
c.	Hyperthyroid is the ans
d.	One other don't remember
10. ear	ly primary teeth lost
	llon- lefevre syndrome T (autosomal recessive, deficiency in cathepsin C, primary teeth lost by 4 old, permanent teeth lost by 14 years old)
11. firs	t sign of multiple melanoma? I chose bone pain
12. the	relationship between Treacher Collin and zygoma is the same as cliedocranial dysplasia and
a.	cranial
b.	clavicle
13. phl	eboliths in?
a.	sinus

b.	vein is the ans
c.	salivary gland
14. mai	n feature of cherubism
a.	bilateral jaw expansion is the ans
b.	multiple radiopacity
a.	c elevates acid phosphatase
15. mos	st common in mandibule premolar region
a.	ССОТ
a.	OKC
b.	OM
C.	fibrous dysplasia
d.	lateral periodontal cyst is the ans
16. sub	mandibular space drainage through which muscle
a.	platysma
b.	masseter is the ans
C.	median pterygoid
17. whi	ch oral pigmented lesion resolve spontaneously?
a.	varix
b.	freckle
C.	melanotic macule
18. how	many percent have access to fl community water?
a.	90
b.	20
C.	40
d.	80 is the ans

19.MO	A of sulfanamid	?	
20. MA	O of sulfonylurea	?	
21. whi	ch one is class 2?		
a.	Vicodin		
b.	Percocet is the ans		
22. INR			
a.	intrinsic pathway		
b.	extrinsic pathway ans		
c.	prothrombin		
23.whi	ch is correct about conjugation?		
a.	adding a molecule to the drug ans		
b.	making the drug more lipid soluble		
c.	increase in the effect of drug		
24. whi	ch of these cognitive behavior decrease in a no	ormal process of aging?	
a.	learning I think is ans		
b.	attention		
C.	reaction time		
25.side	effect of nitroglycerine		
a.	nausea, headache is the ans		
b.	lightheadness, respiratory depression		
26. whi	ch one does not show the dispersing of date		
a.	variance		
b.	median is the ans		
c.	standard error		
27. DM	27. DMF shows?		

a.	caries is the ans
b.	oral hygiene
28. fail-	safe mechanism part of NO machine does not let the increase of NO flew by what percent
a.	a.20
b.	b.50
C.	c.70 ans
d.	d.90
29. Pap	poos board isn't used in which situation
a. quad	rant Treatment of a 14 years old cooperative patient
30. mos	st frequent post extraction complication in maxillary tooth
a.	hemorrhage
b.	alveolar ridge fracture is the
C.	sinus perforationans
d.	infection
31. mos	st frequent post extraction complication in mandible tooth
a)	hemorrhage
b)	infection
c)	dry socket is the ans
32.whe	re do progenitor cells for new attachment come from?
a)	alveolar ridge
b)	pdl is the ans
c)	cementum
d)	connective tissue of gingiva
33.max	imum dose of lidocaine allowed in 4 years old child 16kg
a)	115

b)	74 is the ans
c)	53
34.whic	ch one is correct about pseudomonas colitis
a)	bcs of narrow spectrum AB
b)	bcs of clostridium difficile
35. clef	t lip/palatal in Caucasian?
a)	1100
b)	b.700 is the ans
35. prin	nary principle of behavior modification
a)	stimulus cause behavior
b)	behavior has consequences
36. pati	ent manifests sudden bizarre behavior. What will make her feel better?
a)	epinephrine ans
b)	glucose
c)	insulin
37. mos	st common salivary gland benign tumor? Pleomorphic adenoma
38. less	reoccurrence?
a)	Ameloblastoma
b)	AOT
c)	C. OM
d)	one other option don't remember
39.4 Q	about periapical cemento osseous dysplasia
40pt ha	s a chipped veneer, does't want to remove it. How to fix it?
a.	Pumice, acid etch, resin bond, silane
b.	Sandblast, resin bond, silane

	what does bimaxillary protrusion mean? A Protrusive dentoalveolar position of maxillary and andibular arches that produces a convex facial profile.	
42.	. If the maxillary incisors are placed too far superior and anterior, what is affected?	
a.	S	
b.	D	
c.	J	
d.	F	
43.	pt doesn't have upper 3rd molars. How many forcation do we have in upper jaw?	
a.	12	
b.	14	
c.	8 is the ans now if 6 is in there is 6	
44.	retentive clasp fracture?	
a.	Work hardening is the ans	
b.	Crystal formation in clasp	
c.	Low modulus of elasticity	
d.	High elongation	
45.	mild wear facet in primary dentition?	
a.	No treatment needed	
b.	It is bcs of parafunction	
46.	most amount of bone graft from?	
a.	Ramus	
b.	Rib	
c.	Iliac is the ans	
47.which one has least effect on DURATION of local anesthesia		
a.	Systemic absorption of drug is the ans	

Micro-etch, acid-etch, silane, resin bond ans

c.

- b. Bind to protein in tissue 48. PKa of local anesthesia has effect on Potency a. b. Duration c. rate of onset (Pka is onset and protein binding is duration...lipid solubility is potency) 49. premedication? (it was not based on latest AB prophylaxis) Congenital Heart murmur a. Cardiac stent b. c. Knee replacement 50. which one is correct about automated external defibrillator (AED) contraindicated in pt less than 12 years old a. b. charges whenever there is need for that group said b 51. which one has the least desirable physical properties for a complete denture a. microwave activated resin b. chemically activated resin is b heat activated resin c. d. light activated resin 52. in an appointment for discussing and revealing the result of a BCC lesion biopsy, patient says " doctor, tell me straight, do I have a cancer, or not?" what dr should tell him? a. Do you want me to call a friend or family member to come and be with you? b. Actually this lesion has a better prognosis in comparison to the other lesions
- a. Maxillary anterior ans

Nowadays, chemotherapy has less side effects

One stupid, non-related option

53. most common crown root fractured tooth

b. Mandibular molar

c.

d.

2 other option I don't remember (there might be mandibular PM, don't know, but I answered a) c. 54. the level of a normal alveolar bone crest in a X-ray can be an indication of Level of CEJ a. Level of epithelial attachment b. Apical trabecular bone c. 55. what do you see in pathology of osteoporosis Thin trabecula ans a. Decreased calcification of osteoid b. 56. which one is the disadvantage of composite Low thermal coefficient is the ans a. b. High radiopacity High opalescence c. d. One other option I don't remember 57. when a patient who is frighten by endo surgery says by herself "I am strong and I can handle this situation" what does happen? She became distracted bcs she concentrates on controlling her stress a) b) She manages her stress level (or something like this) because she activates her Self-reliance. (option might be written in other ways, but it was related to Self-reliance and I chose this one) c) Other 2 options were unrelated 58. analog in open tray 59. what oil do in X-ray machine 60. retention form in cl 5 composite? Groove where 61. class 6 composite restoration, too light, what to do? there was not bleach other tooth options Add composite level a. b. Add composite tint Remove and restore again c.

62. higl	h caries risk pt, has anterior composite restoration with marginal discoloration. What to do?
a)	Change the whole restoration
b)	Change 1 mm marginal composite only is the ans
c)	Bleach composite
63.wha	it is not the advantage of LED light cure in comparison to halogen
a)	Life time
b)	Weight
c)	Curing depth
64. dist	cance btw film and midsagittal plan in cephalometry
a)	15cm
b)	60cm
c)	6 feet is the ans
d)	9 feet
65.pne	umbra
66. hov	v much bone around implant
67 how much granulocyte in blood to do elective surgery?	
a)	<u>1000</u>
b)	100,000
c)	15,000
68. first	t manifestation in HIV
a)	Hairy tongue
b)	Multiple opportunistic
c)	Don't remember other options
69. to k	be able to burnish a margin of a gold restoration which one should be exceed?
a)	Modulus of elasticity

b)	Yield strength		
70. wha	70. what impression material has a natural affinity to water? (no hydrochloride in options)		
a)	Polyether		
b)	Additional silicon		
c)	Condensing silicon		
d)	Poly sulfide		
71. Mos	st stable in moisture environment.		
a)	Polysulfide,		
b)	condensation silicones,		
c)	addition silicones,		
d)	polyether		
72. whi	ch one is correct about self-threaded pin?		
Should	be placed on flat surface		
73.whic	ch one has the most possibility of getting ORN		
a)	Receiving radiation therapy 42.5 GY		
b)	Bisphosphonates		
(both w	vere among the options!!)		
74. patient has history of Bisphosphonates medication. Now need an extraction. What should we do? (no hyperbaric o2 in the options			
a)	Refer to oral surgeon		
b)	Do extraction		
c)	Say cannot extract the tooth		
75. what is seen in cellulite			
a)	Lymphocytosis ans		
b)	Lymphopenia		
c)	Neutropenia		

76. whi	ch one is correct about down syndrome		
a)	Affectionate ans		
b)	Cannot learn oral hygiene		
c)	Severe developmental problem		
d)	Not cooperative on dental chair		
77. whi	ch one correct about autism		
a)	Has repeated questionans		
b)	Good communication		
78. whi	ch one has more learning problem		
a)	Boys		
b)	Girls		
c)	Same		
d)	No specific study about it		
79. rub	79. rubber dam placement in a class 5 which extends to the root surface. Hole should be		
a)	Larger than normal		
b)	Smaller		
c)	More lingually		
d)	More buccally is the ans		
80.supr	enumary teeth which stage?		
81. 4 ye	ears old kid, trauma to primary incisor, 5 mm intruded. What to do		
a)	Let it erupt by itself		
b)	Extract to not to interfere with the eruption of permanent tooth ans		
c)	Reposition and splint		
82. treatment for concussion in primary teeth? I said no treatment			
83. moi	sture contamination in amalgam		

- Increases delayed expansion which is a good thing and increases marginal seal
- b) Something related to amalgam strength

Recently rqs 04 /11/17

- 1. What teeth most likely to have crown /root fracture = max anterior
- 2. Which tooth is least like to fracture =mand 2 premolar
- 3. Where you can find the supernumerary tooth = max anterior
- 4. What age is proliferation = 8 weeks
- 5. Primary central incisor erupt = 5-6 month was in the option.
- 6. Bur for porcelain occlusal adjustment =diamond
- 7. Which primary tooth s most like any other tooth in the dentition = primary mand 1 molar
- 8. Which of the following clinical sign is not characteristic of opioid= dilated pulpitis
- 9. Which isnot an advantage of no ni-ti over stainless steel file = resistance of fracture
- 10. What is the shape of access of mandibular 1 molar
- 11. Differential diagnosis of periodontal abscess and periradicular abscess =vitality test
- 12. Lateral periodontal abscess is best differentiated from the acute apical abscess by = pulp test
- 13. What will not regenerate after rct =dentin formation
- 14. 3 partner dentist and hygienist hurts patient who involved in a low suit = only dentist supervising dentist and hygienist
- 15. How long after extraction you insert the complete denture = 8 weeks
- 16. Which one is more affect in male = hemophilia
- 17. Where does the epithelial for a graft come from =donor connective tissue
- 18. Kidney dialysis when is appropriate to put the dental appointment = day after dialysis
- 19. Tooth extraction,3 days later starts to hemorrhage what is the cause =fibrinolysis

- 20. Periodontal regeneracion involves =shapeys fiber ,cementum and alveolar bone
- 21. Which is a periodontal bacteria = staphylococcus was the ans
- 22. Mot commun cause to cause mobility is trauma
- 23. Why the clap break in dental appointment while you are adjusting the denture =I think it too much pression (verify look in dd)
- 24. What cause less allergy =chrome
- 25. The space difference between primary canine, second molar and the succedaneous teeth is called = leeway sace
- 26. Lefort 1 is maxillary sinus
- 27. Where does the epithelial for graft come from after you place it and it is healing = recipient epithelium of donor
- 28. What is the treatment for dry socket =sedative and dressing
- 29. What cause pregnant women to sycope = pressure on inferior vena cava
- 30. Vicodin schedule = acetaminophen and hydrocone
- 31. Best area to place implant =anterior mandibule
- 32. Best angle to place curette roots = 45-90
- 33. Triad of cheft palate ,glossopteris and absent gag reflex is pierre robin syndrome
- 34. What can't the patient not say if upper anterior are too superior and forward for denture =f and v sound
- 35 .pt has won denture for 19 years,now he has a sore on buccal with swelling what do u do = relieve denture in area and re-eveluate in 2 weeks
- 36 .would relieve a mand denture in the area of the buccal frenun to allow which muscle to function property? orbicularis oris
- 37 what prevent corrosion on a noble metal? chromium
- 38 central giant cell granuloma is seen with pts with condicion of /? Hyperparathyroidism
- 39 see caries on xray.
- 40 .xray about intermaxillary suture
- 41Café-Au-Lait Neurofibromatosis
- 42 burning sensation on tongue,, moves around: geographic tongue (learn the definition very well)
- 43 Football player with mouthguard, crepitation of left TMJ, trigger zone tenderness L temporalis, stiffness upon wakening: Myofacial pain syndrome
- 44. What has the highest recurrence rate? Odontogenic keratosis(okc)
- 45 xray of jaw fracture

- 46 .pano of zxygomatic process of the maxilla .same xray found in dd
- 47 If you have lesion of maxillary sinus, what kind of radiograph do you take? 1. Waters
- 48.sialilitithiasis is found whew = warton duct (submandibular duct was as an oprtion)
- 49 3 factor that affect caries initiation? substrate, bacteria, hot susceptibility
- 50 .most common area for caries intiacion? pit and fissure
- 51. dmf index =measure how permanent dentition is affect by caries
- 52 245 carbide burd and 330 carbide what is the different = length distance
- 53 more blades on carbide bur is less efficient and smother surface
- 54 Proximal resistance form of amalgam restauration comes from what ? retention grooves in axiobuccal/axiolingual walls.
- 55 most commun complication of extraction is ? root fracture
- 56 the base of the incision in the gingivectomy technique is located? above the mucogingival junction
- 57. which one is true about implant ?high torque and slow speed
- 58 .where perio tx is more difficult ?maxillary molar
- 59.what is most accurate pulpal test to determine vitally of a tooth with a full gold crown? thermal test 60 .most common salivary glan being major and minor is? pleomorphic granuloma
- 61 ectodermal dysplasia is hereditary . it is not not xlinded
- 62 what percentage of us population on public water supplies lives in fluoridated community ? 74 %
- 63 All of the following are hereditary except...vip
- a. dentinal dysplasia
- b. amelogenesis imperfecta
- c. ectodermal dysplasia
- d. regional odontodysplasia is the ans
- 64. What does hypodontia affect the most is growth of the alveolar bone
- 65. blue mass under tongue is Ranula
- 66Trauma to floor of mouth is Ranula

- 67 .which reabsorption is seen is primary teeth? External root reabsorption
- 68.why is more color stability in light cure? tegma
- 69. X-Ray: Black women, middle aged, anterior radioluceny (can be radio opaque): cemento osseous dysplasia, periapical cemental dysplasia
- 70. Most common place for periapical cemental dysplasia: Lower anteriors
- 71. very well defined round radiolucency in panoramic, posterior mandible below inferior alveolar canal
- static bone cyst (stafne defect) ee xary in google
- 72. first sign of multiple myeloma: bone pain
- 73 what is the oil in the x ray tube for : dissipate the heat
- 74. Max radiation dose: 50 msv or 5 rem per year
- 77. Collimation does everything except:

reduce pt exposure,

reduce operator exposure,

film fog,

reduce average energy of xrays (energy is unchanged) is the ans

78.amalgan failure main reason? Cavity preparation

79.chronic periodontal is most common in ? black people

- 80.what is the correct method of excavation of deep caries .long bur from periphery to the center
- 81. Nitrous oxide is contraindicated in asthma patients .can u put nitrous oxide in anxiety patient .

First is false and second is true

- 82. Acute perio abscesses that require drainage are usually?
- 1-firm localized lesion
- 2-fluctuant localized lesion is the ans
- 3-firm generalized lesion
- 83. Patient who has medical history but is not debilitating but will require medical management and dental modifications –

1-ASA 3

- 2- ASA2
- 84. Failure in morphodifferentiation results in .
- a.size and shape abnormality ,b. peg lateral ,c. macrodontia d. All is the ans
- 85.7- yr old boy has vital exposure of tooth 1st perm max molar. What do you do for treatment.

Pulpotomy

86 Asked what I should have him do about quitting??? They were like multiple things like acupuncture, counseling, smoking cessation drugs and some drug with the letter b or d I put that but I have no clue I put counseling

- 87. What is it called when a patient charges several procedures instead of one?
- a. upcoding
- b. downcoding
- c. unbundling
- d. bundling
- 88. Pt. says, "I do not have time to quit smoking." What stage is s/he in? A: Precontemplation*,
- 89. What test coumadin? INr
- 90. The most prominent psychiatric issue for old people?
- 1-Dementia
- 2-Depression
- 3-both
- 100. What happens with horizontal angulation ... contact overlap revise in dd .
- 101. Class 5 lesion glass isomer; bevel both gingival and occlusal lines = Occlusal No bevel
- Gingival Bevel if on enamel/ No bevel if on cementum (root)
- 102. What does the hypobaric chamber help with I put angiogenesis? New formation of collagen as well as capillary angiogenesis in areas that were resistant to neovascularization in both acute and chronic injuries. Regenerating skin cells also function more effectively in a high-oxygen environment. (hyperbaric oxygen procedure)
- 103. Erosion on lingual it's due to bulimia is true

- 104. Which drug gives tardive dyskansia is phenothiazines
- 105 What condition of the tongue involves the foliate papilla is median remboid glossitis
- 106. Diabetic patient before procedure what to do check HbA1C lvl is true
- 107. Vertical root fracture do not endo
- 108. What isn't in tooth paste like type of fluoride? for me is apf verify in dd or denpin
- 109.cheft lip in usa =1.700
- 110.reverse town xray for condyle
- 111.time for surgical hand washing is 3 min
- 112.a patient has a firmnodule underneath the denture what is it =traumatic neuroma
- 113 . During maintenance therapy pt has recurrent 6mm pocket on M of #4 and D of #20 what is 1st tx option: flap surgery,
- 114. which of the following has a higher chance of
- amelogenesis imperfectadentinogenesis imperfecta dentin dysplasia
- 115. 20. Treatment sequence: emergency, disease control, reevaluation, definitive care, maintenance
- 116. a. Company offers dental insurance to its employees that can go to selected dentist, what is this example of? Closed planel
- 117. Order of bleaching and veneering process: bleach, wait 2 weeks, prep tooth, cement
- 118. What is most common periodontitis in school-aged children:, marginal gingivitis
- 119. Best for interproximal plaque removal in teeth without contacts: interproximal brush
- 120. Location apical position flap contraindicated: max palatal
- 121.what type of bone with best quality and most suitable for retencion of implant? dd said d1
- 122. which primary tooth is not like any other tooth in the denticion .mand I molar
- 123. which is false about naoil it is a chelating agent
- 124 .pt comes back few months after rct and crown with pain upon bitting what happened .= crack tooth
- 125 .crown cement two weeks ago is sensitive to pressure and cold why? occlusal trauma

126.how long before should you stop baby aspirin before surgery?

not necessary to spot it

- 127. What is not true regarding patient with diabetes and perio: .increase gran negative in crevicular fluid
- 128. The face-bow is used to record= relation of the maxilla to the temporomandibular joint.
- 129.black male with erosive lips, erythematous and blisters on his lips, the description says that he also have palmar and planta erosion and blisters, what is this syndrome?

erythema multiform

- 130A major difference between light cured and chemical cured composite is that during setting or in function the light cure material tends to: shrinks rapidly.
- 131. When there is no barrier, protection of dentist. 6 feet; 90-135 degrees
- 132. Shape of access opening for mand.molar with 4 canals. ANS.Trapezoidal
- 133.Pt shows reaction to the LA vasoconstrictor so to recover the reactions u will administer:

Alpha 1 antagonist

- 134 Which of the following is not good for use in taking impression of a cast restoration irreversible hydrocolloid
- 135. Which of the following drugs is most effective as an antidepressant?
- a. Diazepam
- b. Reserpine
- c. Amitriptyline
- 136.Tricyclic antidepressants have a prominent side effect that most nearly resembles the usual pharmacological action of
- a. Codeine
- b. Atropine ans
- c. Ephedrine
- 137. According to the theory that agonists and antagonists occupy the same receptor site, an effective antagonist should exhibit
- a. High intrinsic activity and high affinity

- b. Low intrinsic activity and low affinity
- c. High intrinsic activity and low affinity
- d. No intrinsic activity and high affinity ans
- 138 Which of the following drugs has its primary use in the treatment of the manic phase of depressive psychosis?
- a. Lithium ans
- b. Reserpine
- c. Imipramine
- 139 Gastric acid secretion has been shown to be most effectively reduced with the use of
- d. H1-histamine receptor antagonists
- e. H2-histamine receptor antagonists ans
- 140 Which of the following drugs is often used to treat trigeminal neuralgia? carbamazepine
- 141. The highest risk associated with use of oral contraceptives is thromboembolic disorder
- 142. the various insulin preparations useful in the treatment of diabetes mellitus differ primarily in onset and duration of action
- 143 pic of amelogenesis imperfecta
- 144.Referred pain to EAR IS MANDIBULAR MOLAR
- 145. The maximum amount of nitrous on the machine safety hinge is 70%
- 146.: Anterior permanent tooth most commonly erupts in cross-bite? Max laterals
- 147: what kind of appliance for posterior cross bite and when? Quad HELIX
- 148: Most common cause of anterio crossbite: , lack of interdental arch
- 149 What occlusion when MB cusp of max 1st molar is distal to buccal groove of mand 1st molar Class ii
- 150: Diatalized occlusion w/ upright cental anterior and deep bite: class II div II
- 151: Most common type of occlusion in primary teeth: flush terminal plane
- 152 .face is vertically divide in= 3 planes
- 153 force of mand premolar = 151

154A patient has pain in her mandibular right 3rd molar and cannot take intra oral x-ray. Which of the following would you recommend?
A) Lateral oblique is the ans
B) Reverse town
C) Anterior posterior
D) Lateral ceph
155If a patient has crown restoration and you need to type a fluoride for her to use it a home what
kind of fluoride you will type.
a) sodium fluoride is the ans
b) stannous
c) acidulated
156 Non-maleficence means
a) don't harm is the ans
b) do good
c) truth
157.Day 2 case she has 8 years and cross bite , he asked why she had the cross bite due to early
missing of
A) primary canine group said a
b) primary first molar
c) primary second molar
d) primary incisor
158. When you let the patient to sign the informed consent that's called
a) autonomy is the ans .
b) veracity
c) non maleficence
d) beneficence

157. He gave me numbers for True positive =81 true negative = X and false Negative = X and false positive equal number X And he asked me what is the number for the people that will have a disease or wherever, so I used the equation TP/ TP+FN .true I don't understand that .
158.) When you punch the rubber dam in molar teeth there was a leakage or as I remember above the
high of contour that's due to
A) to close is the ans
b) too far apart
159.If you have two distribution that are asymmetrical that's means
a) normal
B) skewed is the ans
c) bimodal
160 . Dentist treat patient without consent form. What it is called
A. Non maleficence
Battery is the ans
C. Assault
161. When we take a pano for a patient his lower teeth appear elongated and wide what was the error
a) chin too far back is tha ans
b) far forward
c) high
d) close
162 . What make the reaction on the one that has monomer and activator that was using it for prepaing
the secondary impression on the study cast on the lap . its activated by
A) exosermic reaction group said that is the ans I need to check
b) MMA with the monomer
163.Community periodontal index use for some researcher they should contact
a) Scip

- B) HRRSA
- c) CPITN is the ans

164If the patient has maxillary protrusion and we need to bull the maxillary backward which we will Use I think is a I need to check this ans

- a) straight pull gear
- b) cervical bull gear
- c) face bow
- d) reverse bull gear

165During xray you find a tooth with RCT it was asymptomatic and the obturation material byond the apex what you will do

- a) leave it and watch is the ans
- b) apecitomy
- c) redo the RCT

166 If you during extraction of the lower third molar the root tip displaced where will be the common place to displace on submandibular

166. When the patient open his mouth to the maximum intercauspal position 5-7 you will here a clicking noise and before he will full closure of the condyle you will hear a second voice what do you think the cause of the second notice

- a) the disc displaced anteriorly ans
- b) the disc displaced posteriorly

167. Gingsing you can use it with all of the following except one which is the exception? it was the aspirin the exception!

168Numbeness on the right lower molar area what do you think trauma was

A)angle I think is a
b) symphysis
c) condyle
d) coronoid
169. What is not practical to be done by dentist regarding increasing the fee when
a) pt is difficult
b) increase the fee six month without notice to the patient is the ans
170.patient when he open his mouth its deviate away it could be due to
a)condylar hyperplasia is the ans
b) ankyloses
180.this question came twice in my exam with same info and everything !! for the FDA to approve a new drug to be in the market they have to do some test to make sure from its effectivness thats by
a) case history
B) cross sectional study
C) randomized clinical trials is the ans
D)case control study
181 Most prevalence number of wall defect
a)1 wall
B) 2 wall group said this one I need to check in dd
C) 3 wall
D) Combination
182.asymptomatic pigmented lesion on the palate 4mmx3mm what you will do for it?
A) cone beam and excisional biobsy
b) cone beam and excisional and antiobiotic treatment
C) no treatmen is the ans
183.whats the heart rate for a child 3 years I believe ?

a) 60
b) 80
c) 110 is the ans
184. the most prevalence type 2 diabetes will be in
a) black
b) native American
c) Hispanic
d) Asian
185 Case in day 2 ANB angle is 5.8 and he in the clinical picture have cross bite anterior what will be
skeletal class ?
a) I
b) II is the ans
C) III
186 .If the above patient have SNB 81 what will he have
a) mandibuilar prognathism
b)maxillary progna
c) maxillary retro
d) mamandibular anterior teeth and he was asking about Radio lucent
187 I got another picture PA of between the trabecula of the bone close to the apex of the teeth
a) nutrient canal is the ans
b) genicle tubercle
c0 mental foramenndibular retro
Patient 3 years old came to your office and his central incisor had a trauma make it intruded and

188. all the associated tissue was firm what will be the best treatment
a) extraction
b) no treatment just watch it is the ans
c) splinting the teeth
d) splinting the teeth with ortho treatment
189. What is Contraindicated for RCT
a) horizontal fracture
b) biophosonate
c) vertical fracture
d) chipped the inscial of the crown
190 .Patient stand on the corner looking at the floor and his hand is folded together after you give his and introducation what you ask him or do next ?
a) whats bring you here today is the ans
b) why are you angry
c) is my assistant didn't tell you to have a seat
d) is there anything annoy you ?
200.Patient who are having hearing problem what you will do
a) take to the interpretion and discuss everything with him
b) you will try to talk to the patient as he can understand your mouth movement easily is the ans
201. Which of these is carcinoma in citu
a) erthyroplakisis the ans
b) leukoplakiac) lichen planus
d) white spongy nevus
202 Whats the most common in the new year increase in a) root surface caries was the answer
201. ANUG will be spread to all of these spaces except one ?
a) submandibular

b) submental c) Sublingal d) larygois the ans 202 .If patient Case day 2 taking atenolol do you think it will be least effect on Epinephrine than non slelective beta blocker? true 201 Hepatitis A positive can checked by a) HBcg b) HBSg group said b I need to check in dd or google c) no treatment d) alkaline triphostate (it was an enzyme) 202 Each of the following devices are effective in removing surface plaque EXCEPT one. Which is the EXCEPTION? A. Toothpick B. Super-soft toothbrush C. Home water-irrigating device (Water Pik®) is the ans D. Dental floss 203 whih tooth is least likely to be missing? canine 204 trigeninal neuralgia which size .right size side involve 205the most permanet sychiatric probeln for people is depression 206 Which is a characteristic of a gold inlay? A: Axial walls converge toward the pulpal floor 207. Best way to look at alveolar bone loss – bitewing 208 Most commonly accepted theory of dentinal sensitivity? A: Hydrodynamic theory 209. 2 yo kid has 12 cavities on primary teeth, what you going to do =, general anesthesia, 210. By having excess amount of monomer in acrylic can create excessive amounts of what: shrinkage 211. What is the acid in glass ionomer?

Phosphoric acid,
Polyacrylic acid- is the ans
212 Posterior composite failure mostly due to – shrinkage
213 Patient has an all veneer on incisal edge, small pice of porcelain came off and wants you to fix the chip only, what is the sequence of events: microethc, etch, silanate, and bonding agent
214Class III, what kind of surgery?
1-rapid palatal expansion
2- le forts 1
3- BSSO is the ans
4- two and three
5- ALL
215 For a surgical extraction, what does not contribute to developing post-operative pain?
o High-speed drill,
2. Low speed low torque drill,
3. Sharp burs,
4. High-speed drill with water spray ANS
216Vasoconstion acts directly on what?
potency
duration is the ans
systemic absorption ,
Bilibubin
Crenictitus
217.WHICH is not ethical to charge more?
A) difficult pt is the ans
B) with notice every 1 year
C) for pt with specific type of benefit

218.what material do you used when you are going to restoring a class V lesion it extends to the root?
a) composite
B) amal
c)RMGI is the ans
219. After brushing how long until forming mature plaque reappears?
a) 1-2hrs
b) 6-8
c) , 24-36 hrs (24-48 was not an option
220.survival of a graft depends?
A) on the CT of the recipient is the ans
B) granulation something
221.Generalized max denture soreness on the ridge? when pt came for adjustment
a) Candida,
b allergy,
c) increased occlusion is the ans
d) expended DB ridge
222.which one has the worst polymerization shrinkage
a) class 1 is the ans
B) class 2
c) mod class 2
d) class4
223.Most neoplasms in what glands?
a) Parotid is the ans
b) minor
c) subman

d) subling
224 chronic perio, found what cells?
T cell is the ans
plasma cell
225. Aspirin will inhibit the palate aggregation by inhibit?
a) phospholipase A2ans
. b) thromboxane
226 all is true about Periapical Cemental Dysplasia except
A) black female
B) anterior mandible
C) older than 40
D) anterior max is the ans
227. dementia pt, which one the most challenging?
1-ext
2-denture is the ans
3-srp
4-amalgam
228 .lf you have 2 proximal cavities
a) you will fill smaller, prepare larger first ans
b) you will fill larger and prepare the smaller first
C) you will fill smaller and prepare the smaller first
d) you will fill the larger and prepare the larger first
229 pin retained - Which statement is not correct? increasing in number of pin strengthen amalgam
230Best biopsy for small bean sized white lesion?
a) Incisional

b) excisional is the ans
c) brush
231.how many canals does 1st max molar has
A) MB ML P
B) MB1 MB2 ML P is the ans
C) ML1 ML2 MB
232. Anug without systemic manifestation pt, what do u do?
A) Debridement and antibacterial meds
B) Debridement and 12% clorohexidine is the ans
C) antibiotics and something
233 traumatic bone cyst most ass w paget
fibrous dysplasiais the ans
florid osseous
non
234Most common crown to root fracture is on what tooth?
1- Mand molars
2-max molars
3-max ant, is the ans
4-mand ant
235 Prevalence of caries higher based on-
1-Socioeconomic status
2-urban
3-rural living
4-?
236 Gingivectomy is performed when?

a. Pockets (if suprabony pocket, yes) is the ans
b. Osseous defect (no, contraindicated)
c. Recession
d. (gingival hyperplasia/overgrowth was not an answer)
237 4 year old loss bilateral primary maxillary 1st molar, what kind of space maintainer:
a) nance (if it is maxillary)
B) lingual arch
c) bilateral band and loop
238if you want to do osseous correction?
A) partial flap
B) circular flap
C) full thickness flap is the ans
239 defect with mesial, distal and lingual missing is called
A) 3 wall defect
B) cul de sac
c) hemiseptal is the ans
240 morphin binds with?
A) enkalphin is the ans
B) prostoglandin
C) endorphin
241.how do u increase retention in short clinical crown?
A) add proximal groove
B) add facial groove is the ans
D) add box
242.pt with MOD done 1 month ago, complained it hurt when he bits

A) polymerization shrinkage
B) leakage
c) cracked tooth is the ans
243. the retentive arm in resting position should
a) touch 1/3 of the gingiva
B) passive and does not engage the tooth is the ans
244 Most important about root canal material (gutta percha) EXCEPT?
a. Opacity
b. Bactericidal
c. Ease to manage
d. Wall adaptation is the ans
e. Dimensional stability
245. which one has the best prognosis?
A)internal root resorption with perforation is the ans
B) external resorption
246. irreversible hydrocolloid can lose its dimensional shape even during 100% humidity due to
A) imbibition
B) syneresis is the ans
C) hydrophobicity
247. Lingual flange during impression affected by which muscle? Mylohyodeo
248.Metforim(glucophage) is used to treat diabetics
A- type I
B- type II is ans
249Most important dimension that ensures the metal connector between abutment and pontic is sufficient (in 3-unit fpd bridge)?
1-cross section (idk if that makes sense)

2-buccal-lingual
3-occlusal-gingival is the ans
4-mesial-distal
250.Patient presents with blow to face and horizontal fracture of a previously endodontically
treated molar. The fracture is 2mm from the anatomical crown. What should the dentist do?
a. Treat root canal with Calcium Hydroxide
b. Place temporary crown and revisit in 3 months
c. Immobilize
d. Ext ans
251cause of allergic gingivitis
a. flavoring in toothpaste is ans
b. food coloring in foods
c. Fluoride in toothpaste
d. pollen
252 the most effective way to reduce pulp injury during tooth preparation is to minimize dehydration of dentin.
1- True is the ans
2- False
253 Rapid palatal expander is used for which of the following?
1- Crossbite is ans
2- Minimal class III
3- both
254. What do you do to camouflage class 2?
1- Ext max first premolar is the ans
2- Ext max second premolar
3- Both

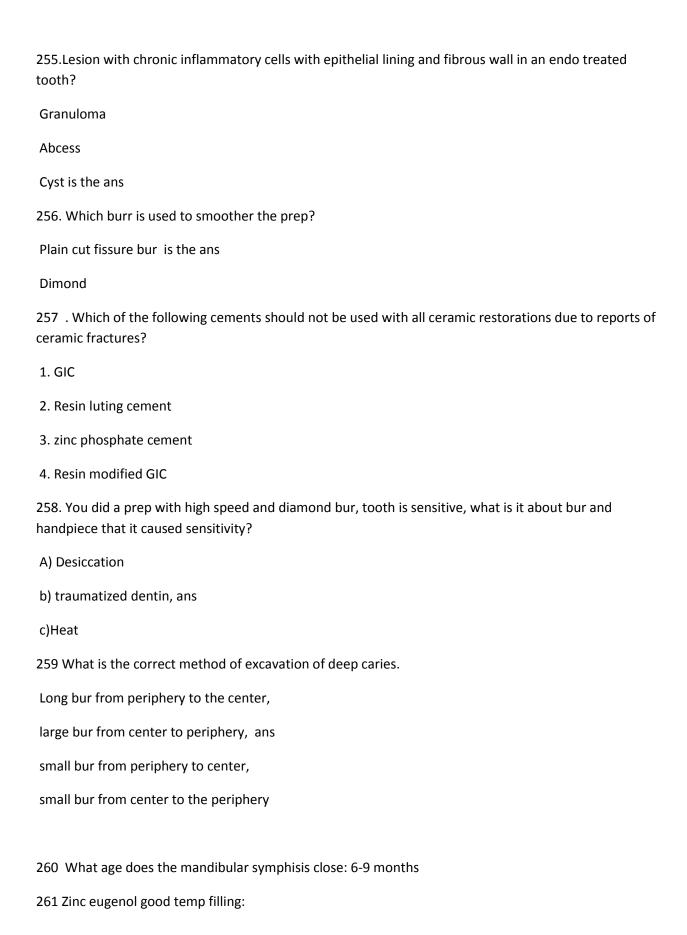

```
1-gives a good bacterial seal
2-high compressive strength
3-high tensile strength
4-good biological seal is the ans
262 Downssyndrome: trisomy 21, which is a description? **
small mandible
Mid Facial discrepancy is the ans
263 Pregnant gingivitis: **
estrogen
estradiol
progesterone is the ans
No plaque in answer choices
264 survival of a graft depends?**
A) on the CT of the recipient
B) granulation something ia the ANS
265.Indirect sympathomimetic drug?
Diphenyl
Amphetamine is the ans
266 Side effect of having TCA and epi HTN
Hypotension is the ans
hyperglycemia
hypoglycemia
265Case q's about side effect of drug that cause altered taste sensation?
Cyclobenzaprine ans
calcium carbonate
```

266. Why is inorganic pyrophosphate in tooth paste:

prevent calcium ans

phosphate crystals

decrease number of bacteria growth

267 Diuresis(excessive urine production) after tx of angina w/ a glycoside? b/c of increased blood flow caused increased blood flow to kidney look for it not sure of the right ans

268 Acromegaly not taken care of leads to: ****

Over growth of mandible

269.Community fluoride: 0.2% / week in underprivileged areas .true is the ans

270 T/F Best way to close 1.5 mm diastmea, which way do you not do it? FULL crown ans is true

280. Why don't put posterior tooth on inclination of ramus? Denture ends before the incline? True

281 .Diatalized occlusion w/ uprght cental anterior and deep bite:

A. class II div II

b. Class II div I

282. Least associated w/ perio disease? Hypophosphatism, acrodynia true or false ans is true

283 Which one would you premedicate?

CHF w/ severe bowl disfuxn,

recent MI is the ans

None

284 .Rct, getting post and core and crwon lenghteningin, why do crown lengthing:

feral effect group said this one not sure

adequate crown length

285. Best way to find out if the crown is going to seat: die space

286. Setting condylar inclination on articular using protrusive , what do with

the pin? Remove the pin

287. The percent of ppl in the US with fluorinated water?? Pretty sure this is 60%

- 288. The longest acting analgesic for a pt that got a impacted third molar extracted? Options were Apirin, Ibuprofin, Naproxen, Acetaminophen . I think is naproxen
- 289. How long you stabilize or splint a mandibular fracture without reduction? →4-6weeks
- 290.Best success for implant location- posterior? → anterior mandible
- 291. Space between implants- 3mm
- 292. Methemoglobinemia is caused by? Prolicaine
- 293. Picture: Amalgam Tatooo
- 294. X-rays/pictures
- o Dentinogenesis imperfecta
- o Coronoid process
- o Ameloblastoma
- o AOT
- 295. palatal root appeared mesial to the MB root of a max first molar where was the x-ray beam directed? MOVED MESIAL
- 296 virgin premolar with short crown is part of FPD abutment, what do you do? a) crown
- 297. Which is associated w/ burning mouth? candida is the ans ,Melkerson Rosenthal
- 298 What is the best indicator for success of intra-pulpal anesthesia? backward pressure
- 299. What trimester is nitrous use contraindicated in? First trimestor,
- 300. . What is stridor characteristic of? Laryngospasm
- 301. Patient shows up with kid always bleeds, discomfort leukemia
- 301 T/F Supragingival alone can eliminate 5mm subgin calc. Supragingival alone is sufficient for treatment it is both false. I need check in dd.
- 302 Pt. allergic to penicillin and has prosthetic heart valve. What pre-med to give? 600 mg Clindamycin 1hr prior to dental tx
- 303 What type of attachment trying to exclude when place barrier after perio surgery? Long junctional epithelium
- 304 Which of the following is FALSE in regards to abuse of the elderly? It is grossly over-reported and exaggerated

- 305 Premolar infection most common in which space? Sublingual,
- 306 Ear pain which infection? mandibular molar
- 307 difference between primary & secondary trauma pdl involve, bone support, mobility
- 308when rpd continues to break? Occlusal trauma, poor design
- 309 least material used in fixed impressions: irreversible hydrocolloid
- 310 A patient comes in and you do a MOD composite. He comes in later complaining of pain, you remove occusal composite replace and pain goes away. What was causing the pain? Polymerization shrinkage.
- 311. Dementia is long term memory or short term memory loss? Short term
- 312 Trigeminal neuralgia is NOT associated with a spontaneous dull ache
- 313 Trismus is usual caused by infection in what space? Masseteric
- 314. if a patient is taking chantix what else need to be included in his smoking quitting regimen
- 1)use nicotin patches
- 2)zyban
- 3)behavioural counsellingis the ans
- 315. how do you identify root caries, 1) dark brown colour, 2) softness 3) roughness and cavitated
- 316. autism patient characerstic, 1)impaired motor coordination2)repetitive behavior
- 317Well controlled diabetics, what will you see
- A. More periodontal disease than non diabetic
- B. Less periodontal disease than non diabetic
- C. Same amount of periodontal disease than non diabetic is the ans
- 318. in tooth borne rpd major support for the prosthesis is provided by 1)denture bases, 2)occlusal rests 319 altered caste technique,,,, 1)support, 2) retention
- 320. Large filler particles in composite increase the strength of hardness? true
- Large filler particles in composite increase polishibility & finishing? False
- 321 Light ortho force cause?

a-relacement resorption b-direct resorption IS THE ANS c-indirect resorption d-severe resorption 322.what type of cells seen in established gingvitis? Plasma cell 323 Pt is evaluated after perio therapy, what would u check? a-attachment loss b-pocket depth c-bleeding on probing (bleeding = inflammation) 324 Loosening and premature loss of deciduous teeth seen in early stage of - hyperphosphatasia hypophosphatasia IS THE ANS - psuodophosphatasia - vit d resistant rickets vit d deficient rickets 325 Patient complains of pain due to oral mucositis after radiotherapy, the pain is best treated with: a. Nystatin b. Benzyl hydrochloride IS THE ANS

- c. Topical conticosteroid d. Morphine
- 326. In constructing upper complete denture against lower natural dentition .when we do the occlusal adjustment? after constructing study cast and treatment plan ******
- 327. Three weeks after insertion of FPD marked discomfort to heat and cold occurs there are no other symptoms the most likely cause is: ? deflective occlusal contact
- 328. which study does not tell association between cause and effect: clinical trial, Descriptive study was not an option.
- 329. RPD Clasp functions, what affects flexibility Yield Strength, elongation S sound Clicking sound of teeth the cause is : insufficeeint freeway space
- 330 indirect retainer function : movement of Denture away from tissue, it its not proper. Major connector stability and rigidity

- 331 FPD Margins of crown not fitting properly: look for proximal contacts,
- 332 Patient complaining of pain after a day and cold sensitivity Occlusal contacts high
- 333In class V amalgam preparation for an incipient lesion, the ideal internal form of the preparation has which of the following features?
- a. Axial wall is flat
- b. Mesial and distal walls converge
- c. Occlusal and gingival walls converge
- d. Axial wall is uniformly deep into dentin FILE SAID THIS IS THE ANS I NEED TO CHECK
- 334. in preparing a class I cavity for dental amalgam, the dentist will diverge the mesial and distal walls toward the occlusal surface. This divergence serve to
- a. Prevent undermining of marginal ridges IS THE ANS
- b. Provide convenience form
- c. Resist the forces of mastication
- d. Extend the preparation into areas more readily cleansed.
- 335. Which of the following has the best prognosis for t/t?
- a. Tooth with external apical root resorption
- b. Tooth with external lateral root resorption
- c. Tooth with vertical root fracture that extends through the floor of pulp chamber
- d. Avulsed tooth that was replanted within one hour
- e. Tooth with a small area of internal resorption
- 336. Which is the least way to treat furcation type 2 involvement? GTR, Hemi-section, extraction
- 337 which bur is used to converge axial wall of the crown, No. 169
- 338cause and effect is not seen in? u need to clarify this ans file said b *****

cohort

coss sectional is the ans check in mosby

clinical trial

339 thyiazides is associated with which ion suppliment?? sodium ,chlorine potassium ,calcium

340. What kind of cement to use to cement a ceramic onlay?? Glass ionomer, resin cement, zinc phosphate, RMGI

341 While viewing a working length radiograph of #5, you discover another root on the mesial shot (x-ray cone mesial). The second root seems to be distal on the mesial shot. Which anatomic root is it?

- a. Palatal
- b. Distal
- c. Buccal is the ans
- d. Mesial

342. For a resin-retained FPD (Maryland Bridge) everything is necessary EXCEPT:

- Wrap around proximal
- o Draw(path of withdrawal)
- o Occlusal rest
- o Chamfer
- o Bevel is the ans

mayo 17

Day-2

Diabetes pt what is preferred -FPD or RPD

Palate with swelling and histological feature like peudostatified columner epithelium and no effect on underlining cortical bone what is that pleomorphic or exostosis?

Case of HTN take medication lisinopril what happen orthostatic hypotension

Aspirin 81mg - needs to stop during extraction if root tip and its easy to extract?

Pt taking HTn drug, aspiring, amytriplin for what u need to consult physician?

Good canine, restored lateral and need rpd for pm and molars on canine one side and molars on leteral side. What u not need and is no need to correct canine bcz its not carious

Case of 5lower incisors and all have PFM and not good perio health. Ask what you have to prescribe? Mouthwash without alcohol, flossing daily? Or another mothwash that prevent hypo-salivation.

Amytryplin cause hyposalivation

Picture of vermillion border damage on lower lip. And lesion >10cm require incisional biopsy .

One picture is like tori and all qn ask on white lesion. Idk

Some qns like what to do with this tooth what is the treatment and optins are rct, post and core and cementation and that tooth is absent in xray .

I have 2-3 qns like that that i cant fine anything in xray.

Read post and core i mean looking like what its thick, thin, long, short, normal size. Require 2-3mm guttapurcha under that.

Read which medication cause xerostomia

I took it yesterday/today may important q

- -Amalgam rest fail why?
- -About 10 different gs of Acetaminophen, favorite for pediatric pts.
- -RPD qs were about clasps, retention, stabilizing, balance they used different terms for each...in RPD what is contraindicated with the clasp? Big amalgam, PFM or Composite rest
- -Complete DD had horizontal dimensions can cause overlap of teeth, a lot of vertical dimensions can cause all except??
- -oral pathologies were in different places FOM, angle of the Mand, max torus,
- -read all the síndromes that can cause supernumerary teeth all
- -pharma I had like 100 Qs between corticosteroids, pain killers, xerostomia Medicines and contra, lithium as Medicine for psicothic pt like 20 qs about lithium so read about it.
- -Medications can cause osteo necrosis on the max arch majority
- -Tylenol 3 about 20 qs of inidication or contra
- -implants and tooth distance 1,2 or 3 mm?
- -torque handpiece for implants

-restorative was mainly amalgam and heat damage to the tooth
-no osha
-no FDA
-different type of studies majority cohort, cross secc
-flaps designs for gingivectomy?
-tons of wear deseases can cause blue stain on your teeth,
-couple of incision biopsy qs
-a lot of qs for perio ask about initial treatment for the patient? So read carefully some said final treatment
-most of the time the initial treatment was SRP or medical history or prophylaxis it depends you have to read it first,
-corticosteroids can cause osteoporosis? Arthritis?
-TMJ nerve affected by arthritis??
-treatment for hair loss I had no clue about those meds
-everything is changed the sentences an words so have to figure it out using academic languages.
Day 2
Very easy
-3 CD cases
-3 Ortho cases pedo
-3 RPD cases
-1 immunodeficiency pt
Everything was treatment plan and contraindicated tx
More recently 04/9/17

- 1. What first? They give sequence like bleaching, 1-2week, cavity prepration composite
- 2. retention resistance form for Gold
- 3. Pain like pulpalgia and its after extraction options are like traigeminal neuralgia, pulpal pain. Pulpal neuralgia and one more...
- 4. Which resorption seen in primary tooth- options are external, internal, replacement, inflammatory
- 5. read Fluoride chart of which age need how much F.. they asking how much NaF need in i think 3 yrs of age so F and i think add .5 for Sodium
- 6. GIC bond chemical
- 7. Amalgam failure cavity preparation
- 8. Systemic desensitization exposure
- 9. When microleakage in amalgam 2 to 3 week after
- 10. New restoration apthus ulcer
- 11. Which one is not reason of post operative sensitivity- cusp deformation, gap from microbes, gap leakage and mov of fluid
- 12. Which one is not topical delivery technique in perio- CHz, doxy gel, metro gel, minocycline powder
- 13. Zoe good seal
- 14. Linear radiopagur or lucent?
- 15. 45 yrs female only stain on pit nd fissure- observe
- 16. Damage apically and not respond to EPT? Blood supply intrupted, nerve transmission stop?
- 17. Suppuration present and tooth asymptomatic, nacrotic pulp or verticle root fracture?
- 18. +ve rack angle in files or reamers
- 19. Child tooth best reliable test- purcussion, cold, heat, ept
- 20. Necessary for a test to be accurate-validity
- 21. Transperent dentin reminralize or not
- 22. Critical yrs for fluorosis
- 23. Highest F- tooth paste, varnish, water,
- 24. Which is not cause xerostomia- opioid

- 25. Shrinkage due to creep or c factor high
- 26. Conical caries- smooth surface
- 27. Middle reduction for porcelain veneer 0.5
- 28. Ideal biological width after crown lengthening 2mm interproximal, 3mm, 1mm all aspect, 3mm all
- 29. Overhange due to improper mateix or improper wedge
- 30. Why more color stability in light cure? Tegma, PmMA, more nitrite
- 31. Must read RPD with basics
- 32. Cone wax technique- putting in sequence
- 33. Apical biopsy granuloma
- 34. Depends on pt posture- VdR
- 35. Class 3 Kennedy no require indirect retainer
- 36. For flexibility which clasp use- cast alloy, wroght wire, basemetal
- 37. Amentadin for parkinsons
- 38. Palatel tori when should remove between hard and soft palate, middle of palate, interfere with pps
- 39. Must read erosion, abfraction and attrition cause and treatment
- 40. Cross section of mandi incisors- oval
- 41. Require tray adhesion- c-sillicon
- 42. Phosphate bonded temprature- above 1100c
- 43. Upper part of capsule which fibers- capsular or discal
- 44. Must read value, chrome, hue ask basics
- 45. If pt had difficulty in s,ch what is the problem
- 46. Major conmector rigidity, support, stability, retention
- 47. Vasoconstrictor- cocaine
- 48. Pic of geographic tongue on lateral view of tongue
- 49. Pano of ear lob

- 50. Something is on relation between MAO and epinephrin
- 51. Gout probencide
- 52. Read antagonist physiologic and competative
- 53. Less plaque in which dz
- 54. Must read implant distances
- 55. Salio in submandi and warthons duct
- 56. Establish stage- plasma
- 57. Must read qns back from pm section in mosby
- 58. Erythromycin and theophyline not given together cause toxicity in COPD
- 59. Which one is schedule 2- pentobarbital.

Recenty rgs 4-11-17

These are remembering questions. Day 2 it depends on how much clinic knowledge you know and memorizeing the side effects of the drug associated with different diseases.

Thiazides if it works for or with K, Cl, Ca, Na....don't know that answer but I answered K

After making the crown the lab didn't reduce the lingual cusp the mandible start to deviate to the left side!! What interferences or cusps caused this movement!

- 3- lower pm which forceps is used 151
- 4- convergence =bur#
- 5- pictures of Periapical Cemento-Osseous dysplasia a
- 6- nutrients canals pic
- 7- maxillary process
- 8- smoke cessation drugs and there side effects
- 10- questions that was describinung all the characteristics of Geographic tongue
- 11- Bacteria in healthy mouth

- 12-Which type of interleukin in most common after perio disease—IL-1�13-Interaction of propanolol (B-blocker) with epinephrine is best described by synergism o Increases the effects of epi so risk for Hypertension and bradycardia�14-Antipsychotic with irreversible side effect
- 15-200) Working side interferences
- 16- patients start to have bazaar disorientation what do you give him? I can't remember the choices
- 17- CDC
- 18- downcodeing
- 19- 72 year old women who has Alzheimer's is having a gingivitis and the husband and the husband is the one who is taken care of her, she needs an instruction about her oral hygiene: I answered the Doctor should go with oral hygiene instructions with her husband
- 20-patient swallowed a crown which position- Trendblerg
- 21- medications used for all types of epileptic. Diazepam, Phyontin, carbomabzin
- 22-Ferrule effect Important for crown lengthening •23- supernumerary teeth seen in which disorder
- 24-Classical symptom of asthma is

Wheezing on expiration

- 25-Alveolar osteitis, what do you do? Dressing with sedative
- 26-when should the child start to speak clearly
- 27-overlapping = fix the horizontal angulation �28- complications of child after taken more then 2g fluouroide .

More rqs 4/14/16

- 1. Side effect of corticosteroids -osteoporosis
- 2. Alain cause of Alveolar osteitis (another name of Dry Socket) -dislodged clot or fibrinolysis ,
- 3. 3.how morphine cause nausea ? 1.5-2.5-year child is more prone to injuries because. a. Due to accidental prone. b. Overprotective parent. c. Abuse. d. No fully coordinated development No fully coordinated development

- 4. 4. Minimum distance between 2 implants 3mm
- 5. 5.Most important when selecting shade? value, translucency, chroma, hue? Value
- 6. Well controlled diabetic patient has the same periodontal status as non diabetic
- 7. 7. Gardners syndrom. Gorlin syndrom,
- 8. Probing depth is 5 and prob pass 2 mm apical from CNJ how much is the attachment loss
- 9. Aspirin is contraindicated-asthma patient
- 10. Patient is taking propranolol and you give epi and BP rises -why , and which receptor responsible for that--A1,A2,B1,B2
- 11. Best test for patient with warfarin. INR, PT time
- 12. Which is the antibiotic prophylaxis for patients with allergic to penicillin Clindamycin 600mg
- 13. What has decreased over time in adults- edentualism
- 14. Referred pain to ears- mandibular molars
- 15. Heart rate of 4 year old child -110,130, 70
- 16. If tooth is not responsive to cold next step that u should do- extraction , root canal, nothing , pulp test
- 17. Drug to treat dry mouth pilocarpine
- 18. Patient is asthmatic and has ADHA and takes B2 agonist and amphetamine which drug causes his insomnia and bad apetite?
- 19. Which drug dose not cause gingival hyperplasia -digoxin
- 20. Which structure is damaged during free gingival flap surgery taken from palate.
- 21. The mesiobuccal incline on the mesiobuccal cusp of mandibular molar (with stainless steel crown) has wear this is because of movement in which direction(s) 1. working 2.non-working 3.protrusive 4. Retrusive 1 and 3 is the answer
- 22. Pyogenic granuloma pic
- 23. Xray tip of the nose
- 24. Calcified structure xray behind mand ramus from options I put calcification in parotid
- 25. If doctor treats without cancen

- 26. To increase the patient's VDO by 4mm-- the dentist should make new records of CR –
- 27. established stage of gin. --plasma cell
- 28. What causes plasma cell gingivitis? flavoring in toothpaste Cinnamon gingivitis
- 29. Class 3 on central incisor composite extends to facial. Pt concerned about esthetics. Heavy marginal discoloration
- 30. What do you do when you use calcium hydroxide for pulp capping? -- add glass ionomer liner after CaOH2
- 31. The reason of high pressure in pregnant women
- 32. Premolar has apical infection and it will spread into I put sublingual
- 33. Most hematoma after what injection -I put posterior superior stridor
- 34. After IAN block patient gets infection of which space -I put pterygoid ,options was masseter , submandibular ,
- 35. What may lead to osteonecrosis of bone after radiation therapy? -1) thicken calculi canal 2) weak bone 3) damaged blood supply; -3. Xray mucocel in max sinus.
- 36. Pt has ulcer with inflamed gingiva, histologic exam shows detached epithelial from basement membrane BMMP (benign mucous membrane pemphigus
- 37. Q What is the most common primary occlusion, and what primary occlusion will be class ii in permanent occlusion -distal step
- 38. Very short clinical crown, you prep for a metal crown and it is lacking facio-lingual resistance. You would do --I put proximal and buccal groove Pic. Of hyperkeratosis
- 39. Which of the following statements is true regarding the radiographic appearance of furcation Involvements-- Bone loss is greater than it appears on a radiograph.
- 40. Hep.b surface antibody -not carrier
- 41. A lot of translucency on pontic"s gingival 3rd what is the reason- wrong shade selection or wrong metal thickness Modified pontic,
- 42. Qs about Working and non working,
- 43. Dentinogenesis i.
- 44. ,corticosteroids .
- 45. ,biphos . .

- 46. Qs about indirect retainer`
- 47. Sam Notes:
- 48. Local anesthetics simple cal
- 49. Ccf features : dyspnea pedal edema
- 50. Implant contra . no option of severe disease but something like age , sex , bone nature
- 51. Anxiety def by frued and ericsson
- 52. Varience def
- 53. Preloading of implant whats the major concern
- 54. When is palatal tori indicated for surgical removal
- 55. Pt with renal insufficiency what alteration should you do to digoxin dosage increase or decrease
- 56. Lip cancer survival rate \
- 57. Coefficient of thermal expansion best way to get retension on short crowns
- 58. Pt wit gag needs to take x ray? management
- 59. Occlusion qs simple
- 60. Bone drilling tem for implant; 29, 36, 57, 70
- 61. Resistance and retension form def
- 62. What anesthesize the posterior soft palate
- 63. Mucocele formed by
- 64. 4mm sinus opening to sinus after extraction no option of suture
- 65. Got 2-3 ga regarding calcification of perm den
- 66. Preeclampsia
- 67. Syphilis most infective stage
- 68. 8 mo old preg extracted two teeth which med you give
- 69. Zygomatic process x ray identification
- 70. Smokers palate picture

- 71. Got 2-3 questions about antibiotic prophylaxis new guidelines day 2
- 72. Osha –know osha well
- 73. What are all included and not included in informed consent
- 74. Pt is on proponolol and epi given what happens
- 75. Dentist changed shade of teeth what happens
- 76. Nsaids action on platelets
- 77. What causes super imposition on x rays
- 78. Indirect retainer, rest, position
- 79. Taken the cast impression and you want to increase the vd by 4mm what to do
- 80. Question on osha something abt prevent spread of infection of disease in employees
- 81. What will do some tooth mobility prior to periodontal surgery
- 82. Leukoplakia tongue pic
- 83. Clinical trial test dentinogenesis imperfecta x ray
- 84. Folic acid intake in pat for?
- 85. Conta on no some weird options
- 86. All forms of pulpal disease know all about them
- 87. Abscess can be released from perio pocket or not
- 88. Fetid odor ? hyperglycemia
- 89. Drugs for neurogenic and maniac disorders
- 90. Intrusion in 3 year old what to do
- 91. Concussion in child what to do
- 92. Pat, asks abot sterilization what did you say
- 93. Altered cast
- 94. Le fort 2
- 95. Diag of periodontitis

- 96. Bio width know location
- 97. Distal ext rpd
- 98. Rigid connectors
- 99. Leukoderma

Surgery in a pt undergoing dialysis 3 times per week should be done 1 day after

suppressed if taking
1) 20mg of cortisol 2 week for 2 years

A person drinking 1 litre of water containing 1 ppm fluoride gets how many grams of fluoride 1gm $\,$

Which is not related to toxicity of LA

atrophy of adrenal cortex is seen in pt taking

vasocontrictor effect of epinephrine in LA can be overcome by alpha antagonists and non selective beta agonists